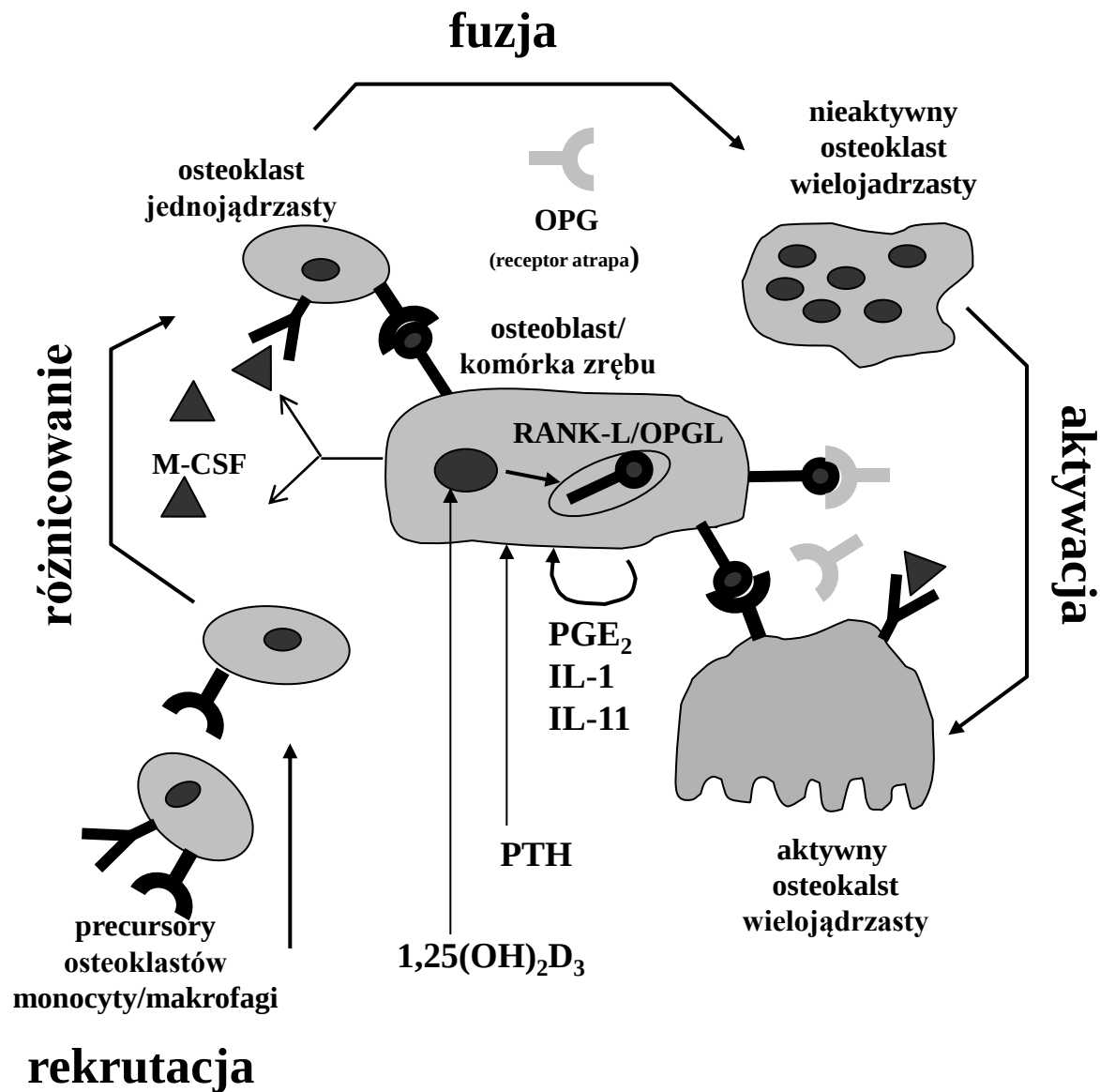
Komórki kości



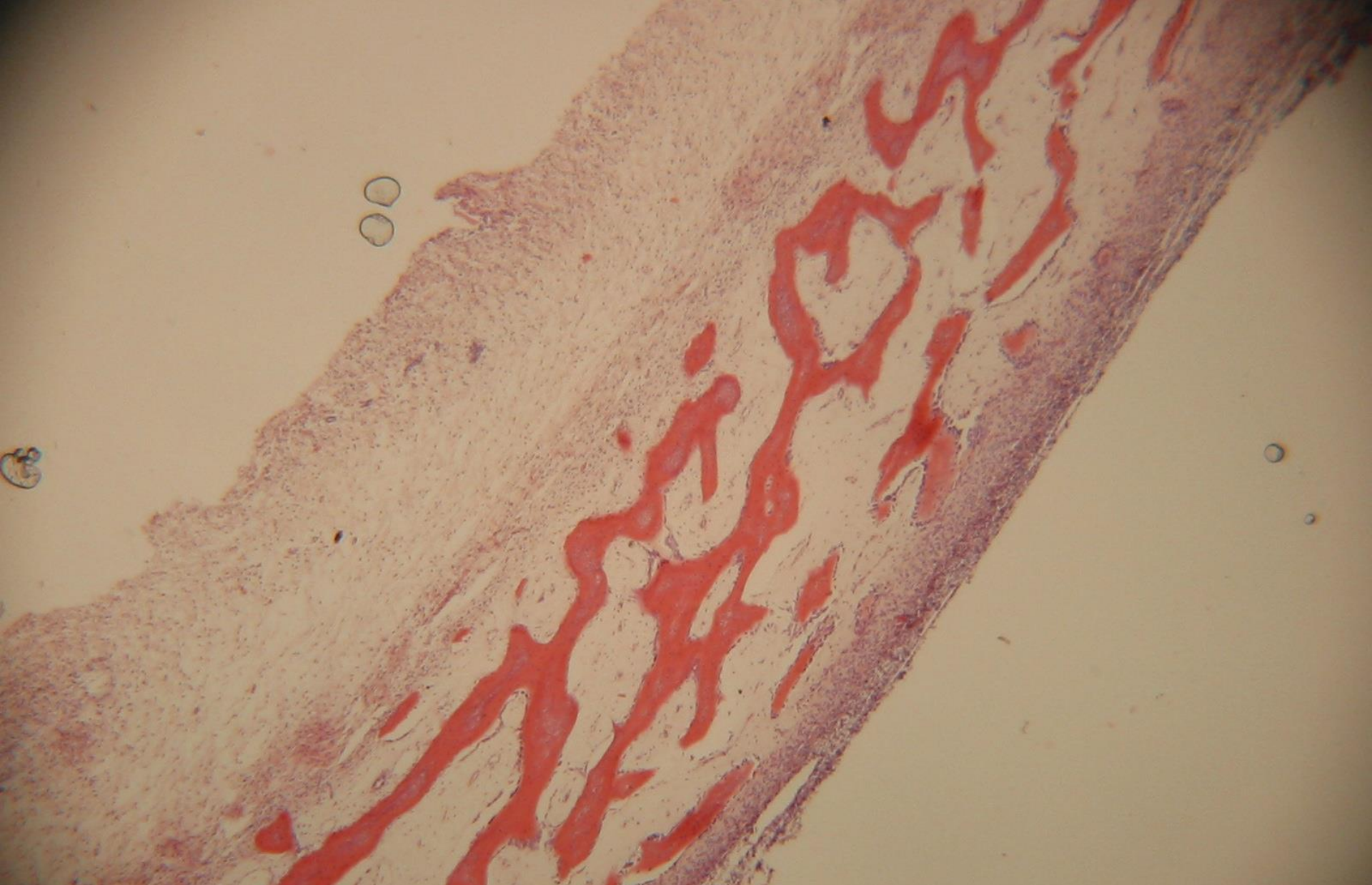

Powstawanie kości na podłożu błoniastym
Układ beleczek kostnych



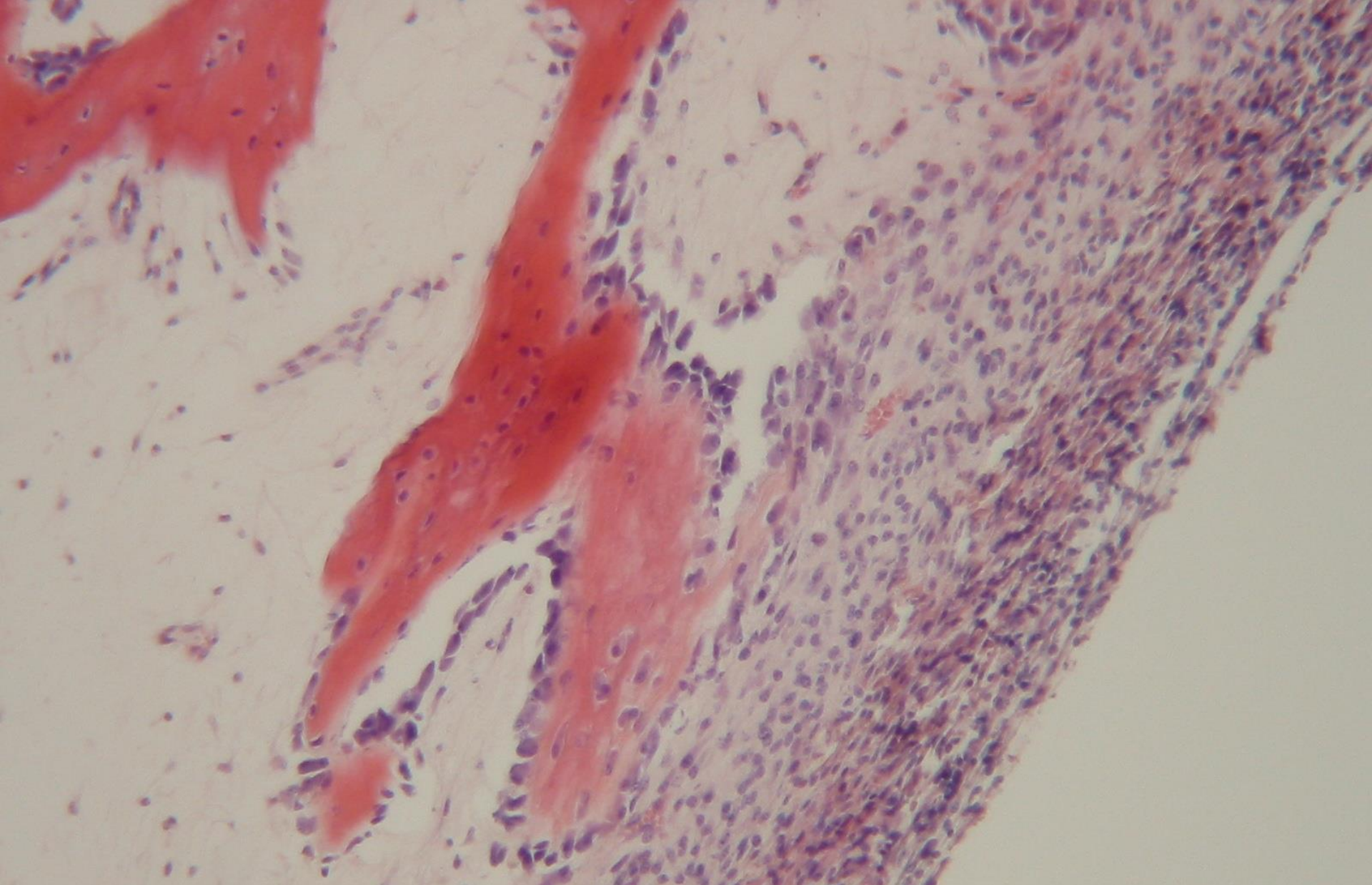

Powstawanie kości na podłożu błoniastym
Struktura beleczki



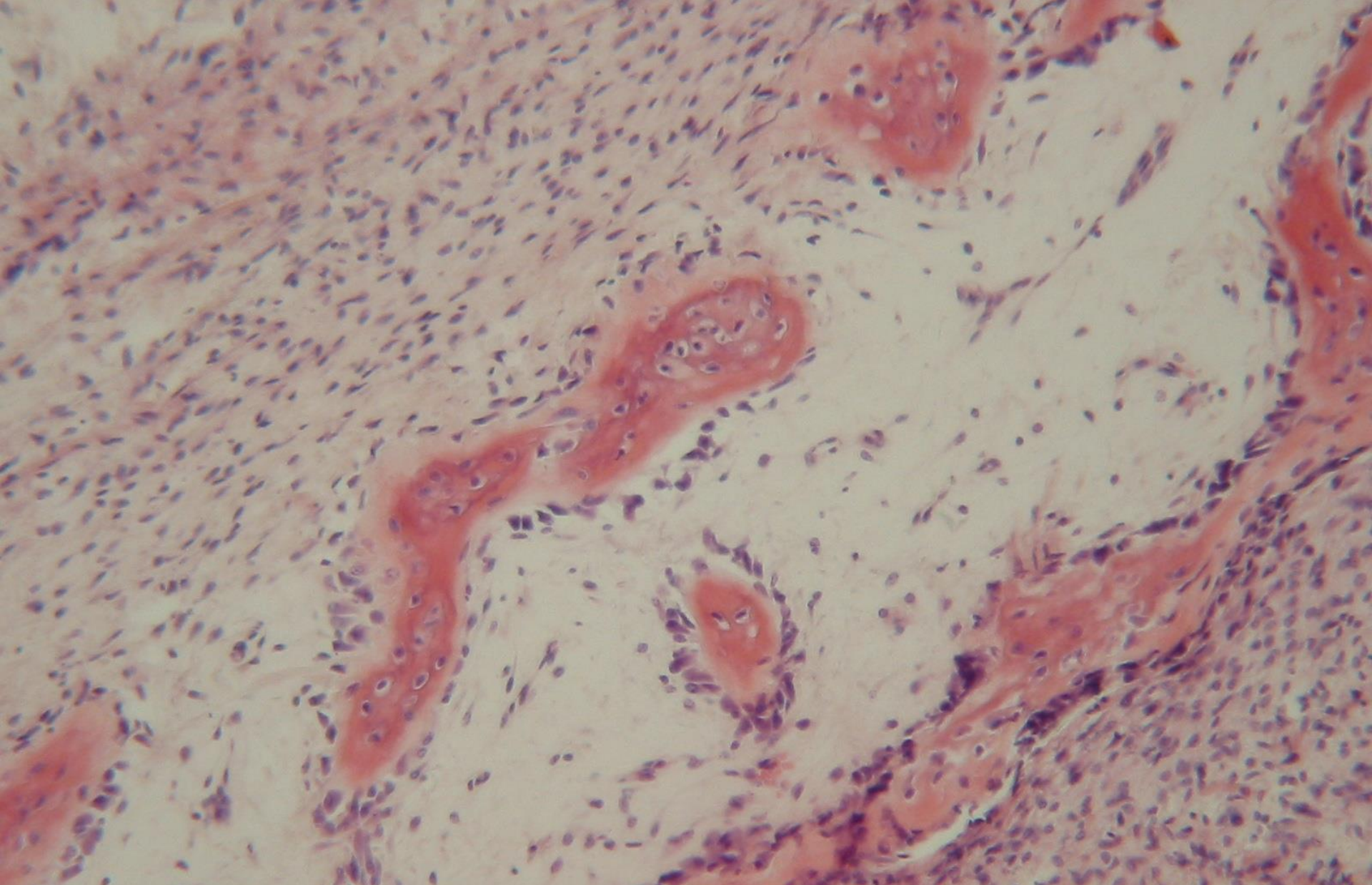

Powstawanie kości na podłożu błoniastym
Układ beleczek kostnych, kostnienie



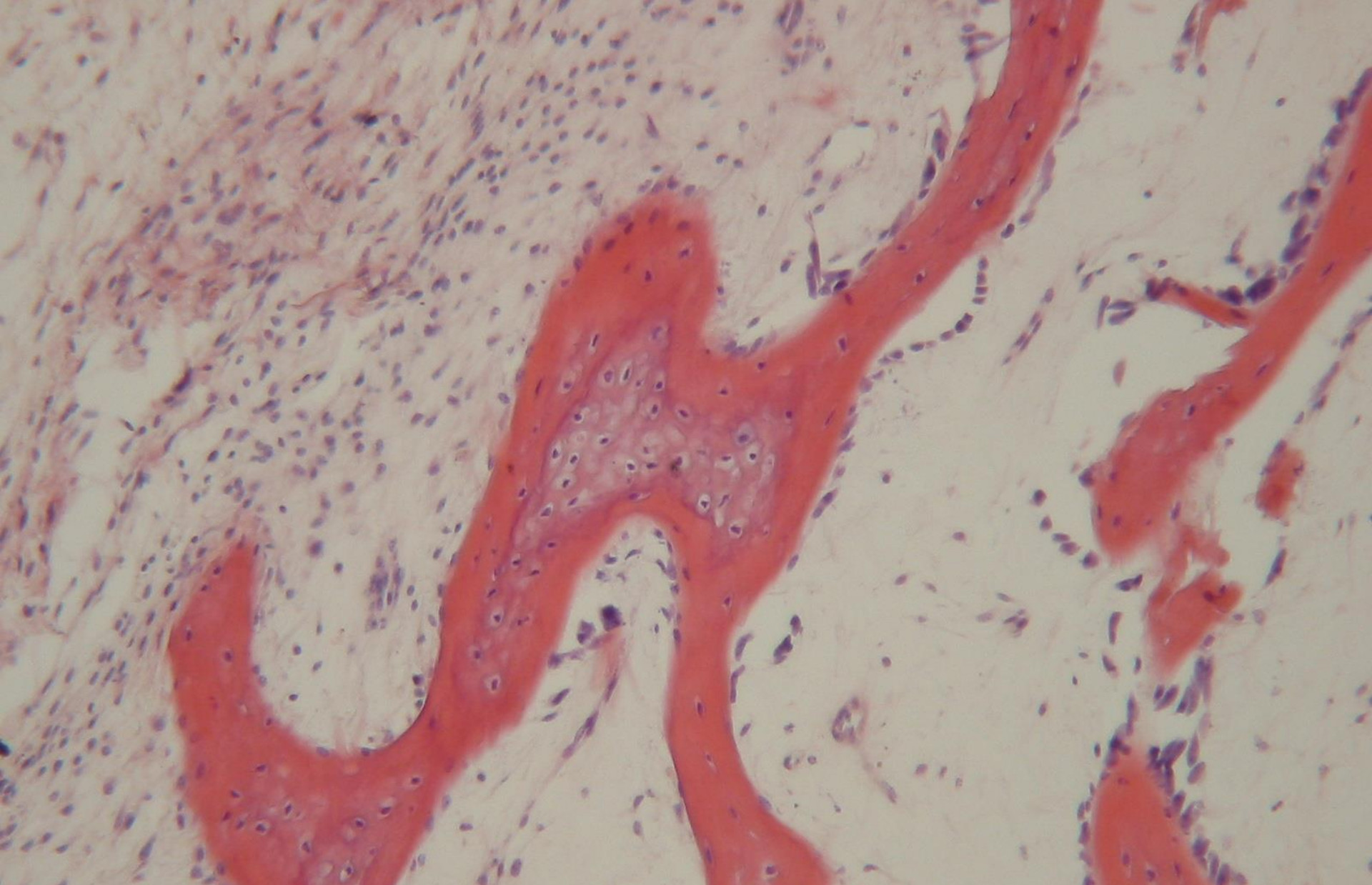

Powstawanie kości na podłożu błoniastym
Struktura beleczki, kostnienie



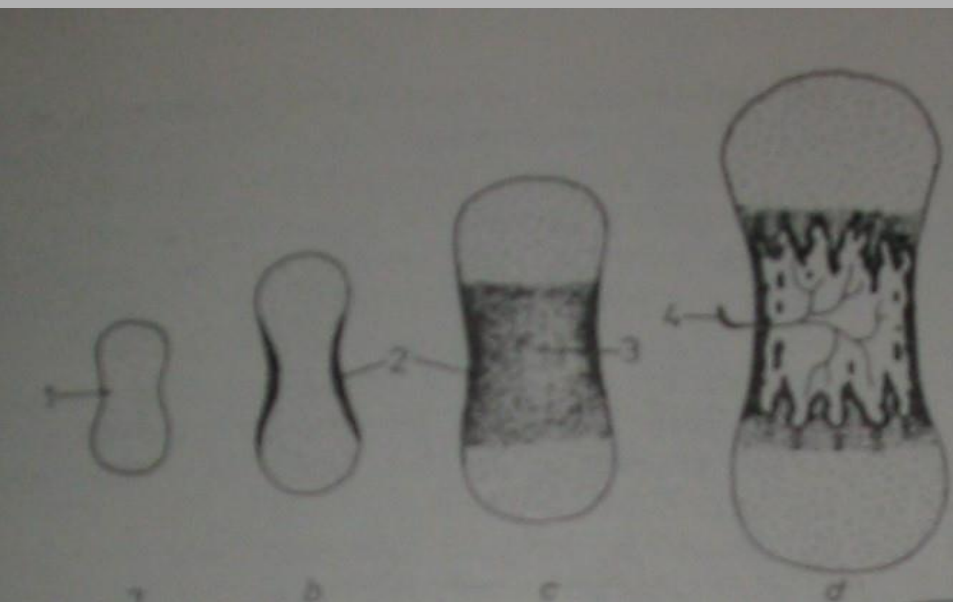

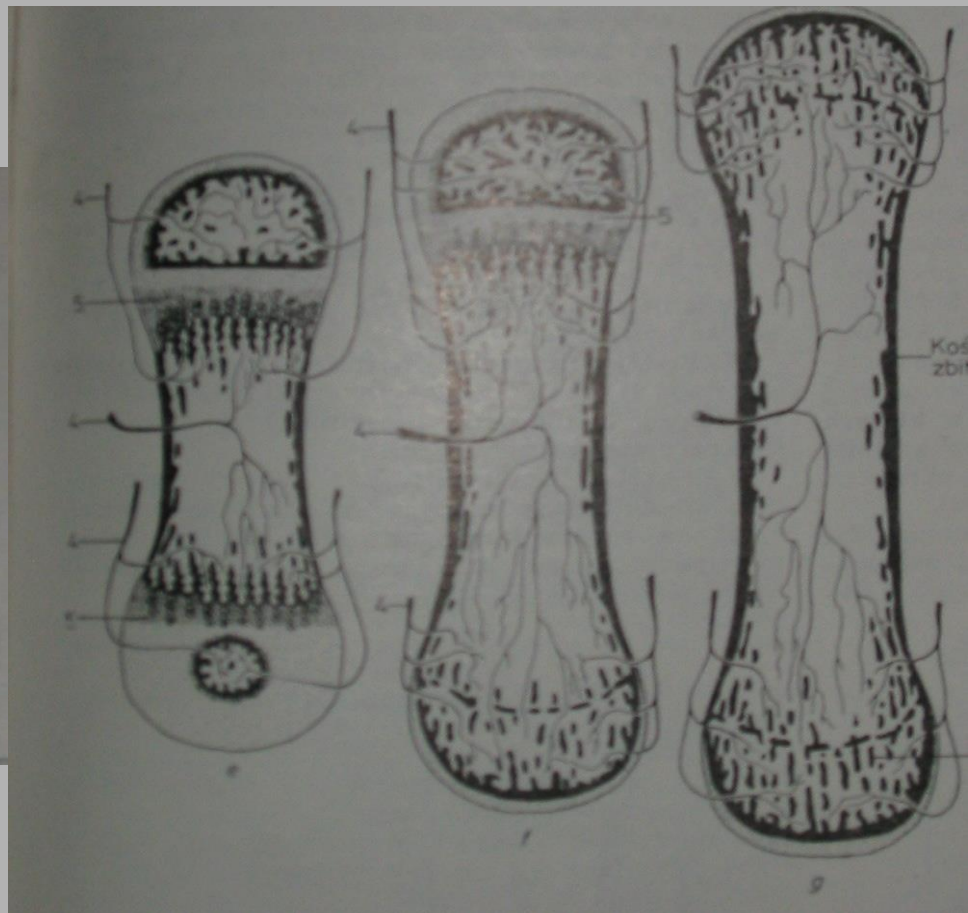

Fazy kostnienia na podłożu chrzęstnym



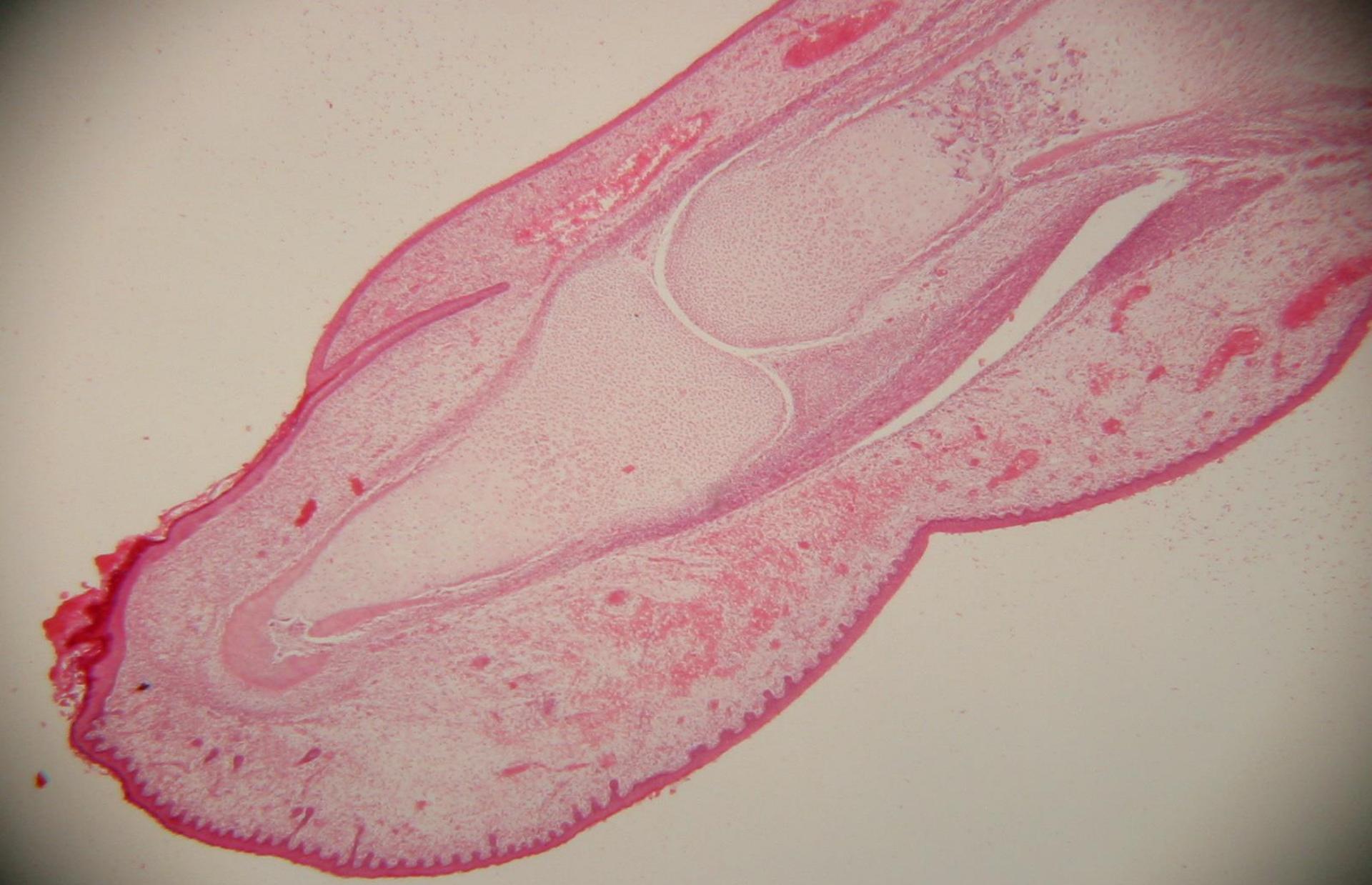

Wczesne stadium kostnienia na podłożu chrzęstnym
Model chrzęstny



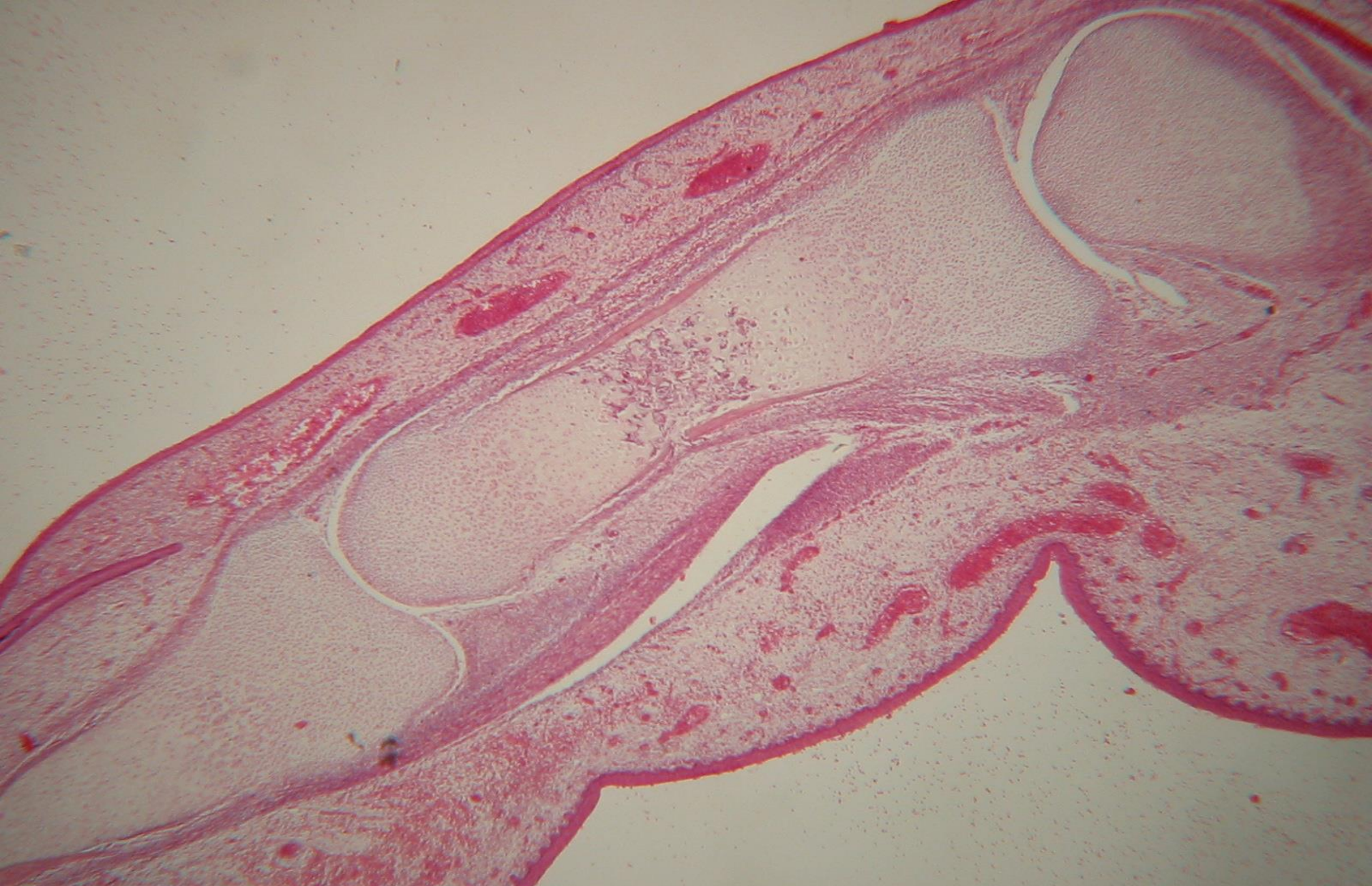

Wczesne stadium kostnienia na podłożu chrzęstnym
Mankiet kostny, pierwotny punkt kostnienia



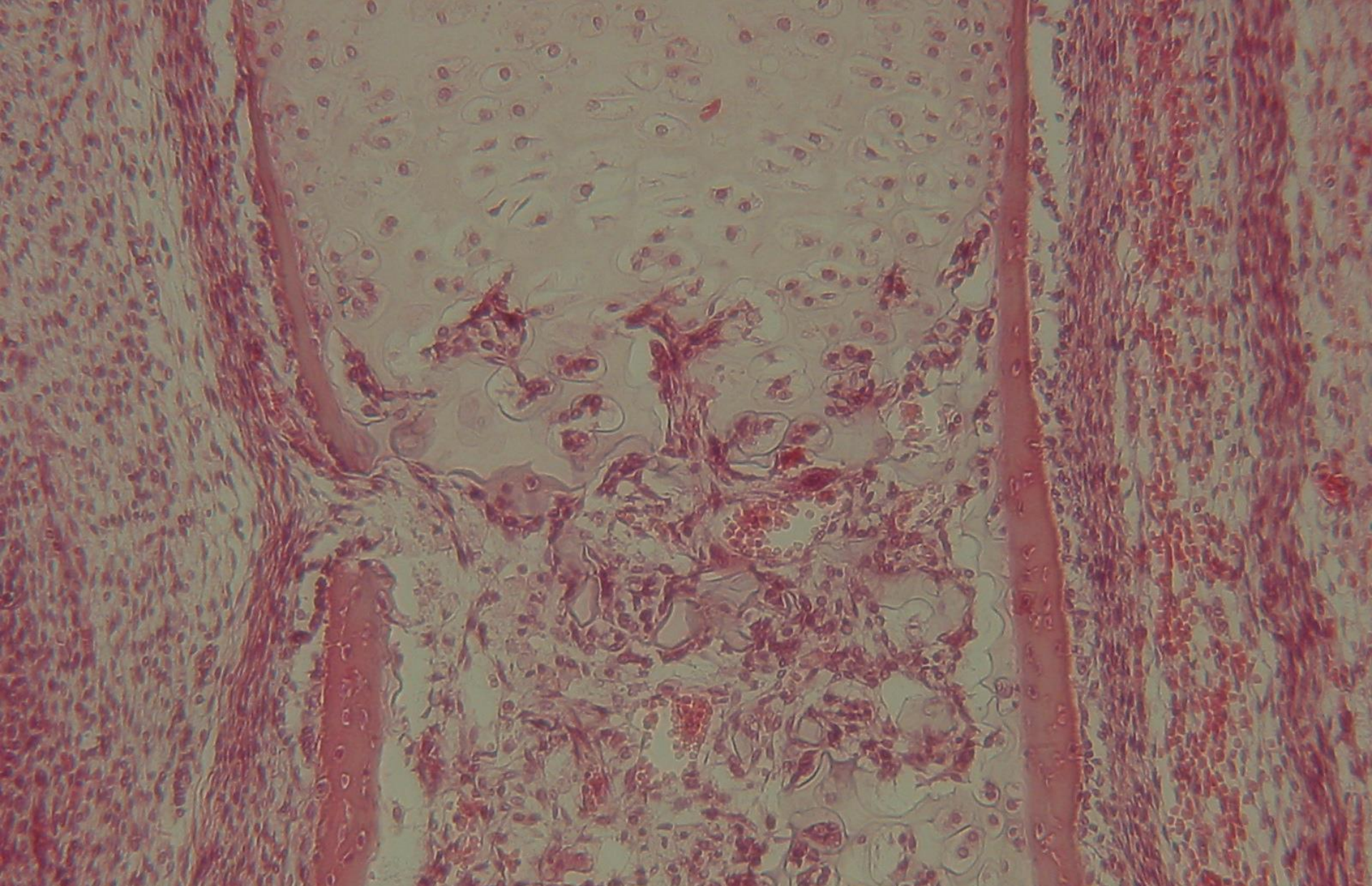

Wczesne stadium kostnienia na podłożu chrzęstnym
Mankiet kostny, pierwotny punkt kostnienia



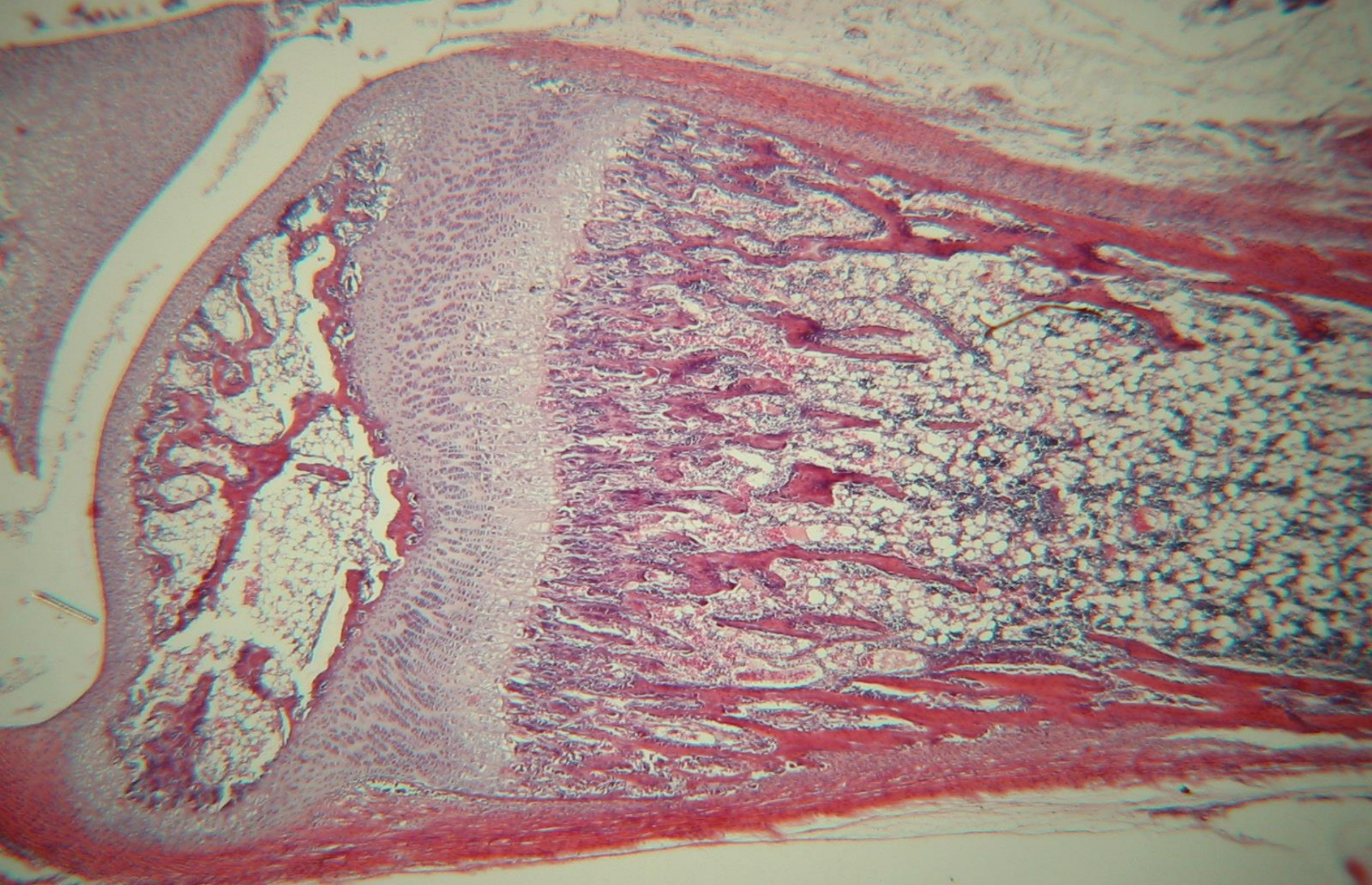

Późne stadium kostnienia na podłożu chrzęstnym
Wtórny punkt kostnienia, chrząstka wzrostowa



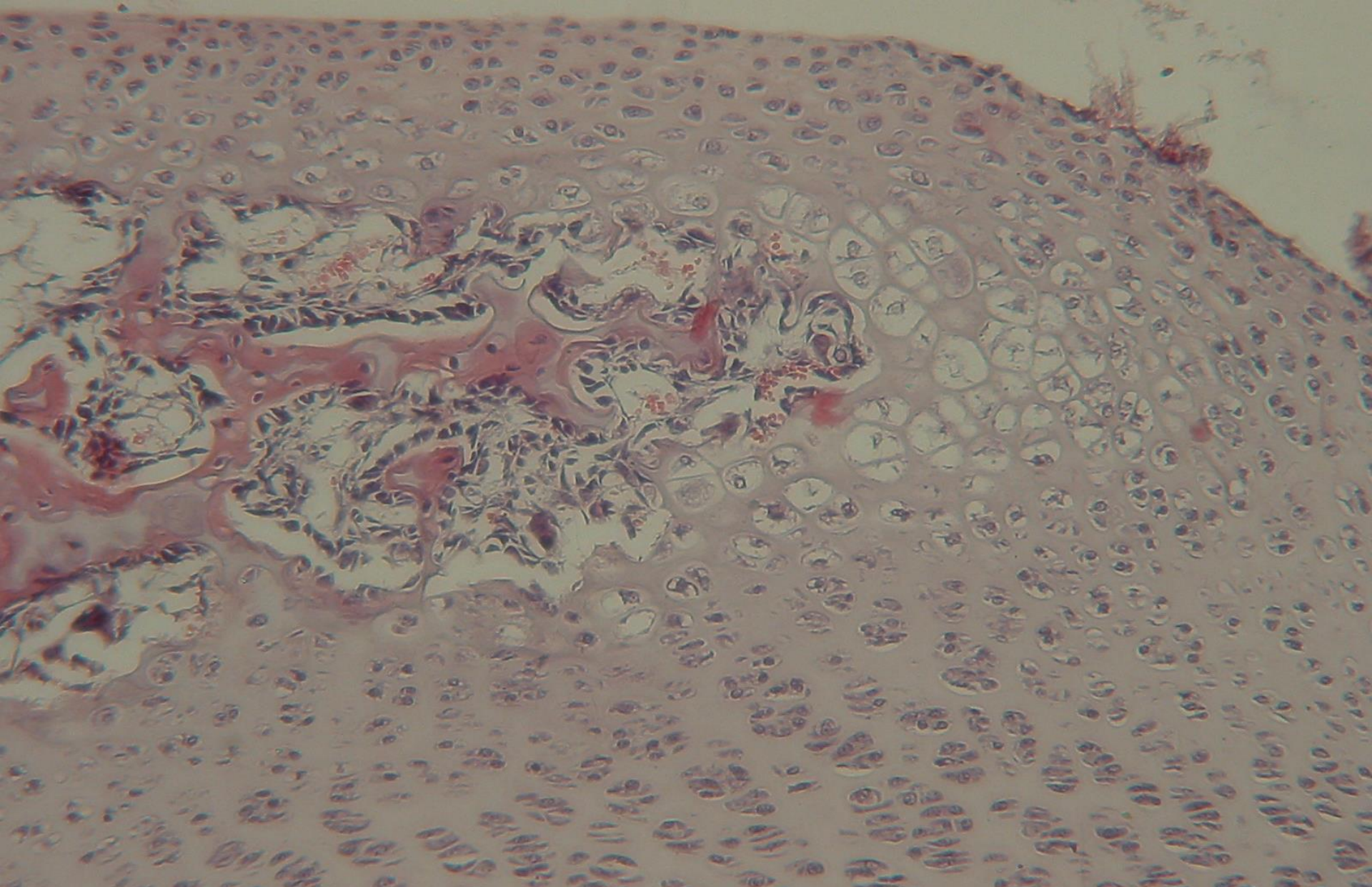

Późne stadium kostnienia na podłożu chrzęstnym
Wtórny punkt kostnienia



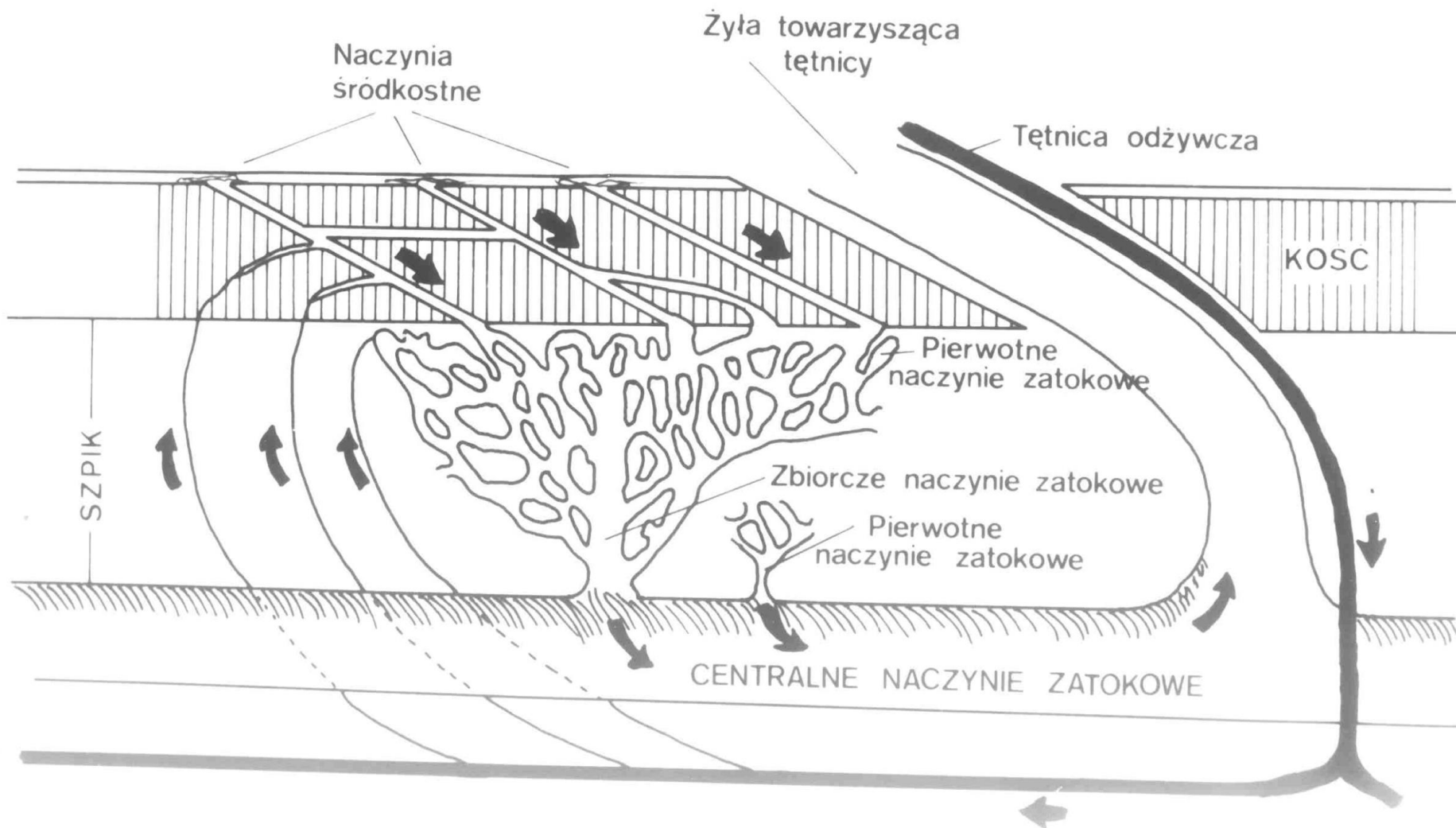

Ukrwienie kości (schemat)



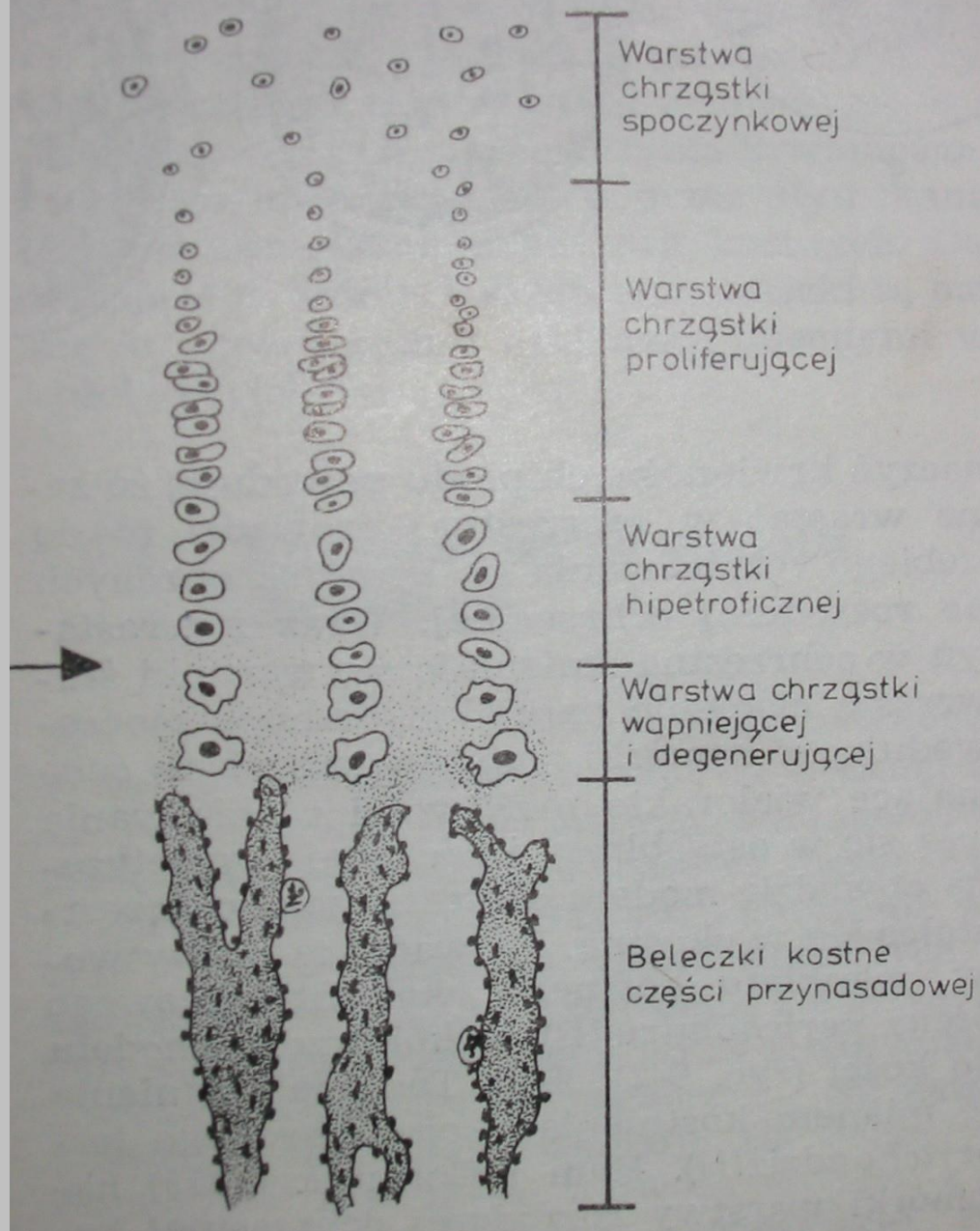

Strefy chrząstki wzrostowej



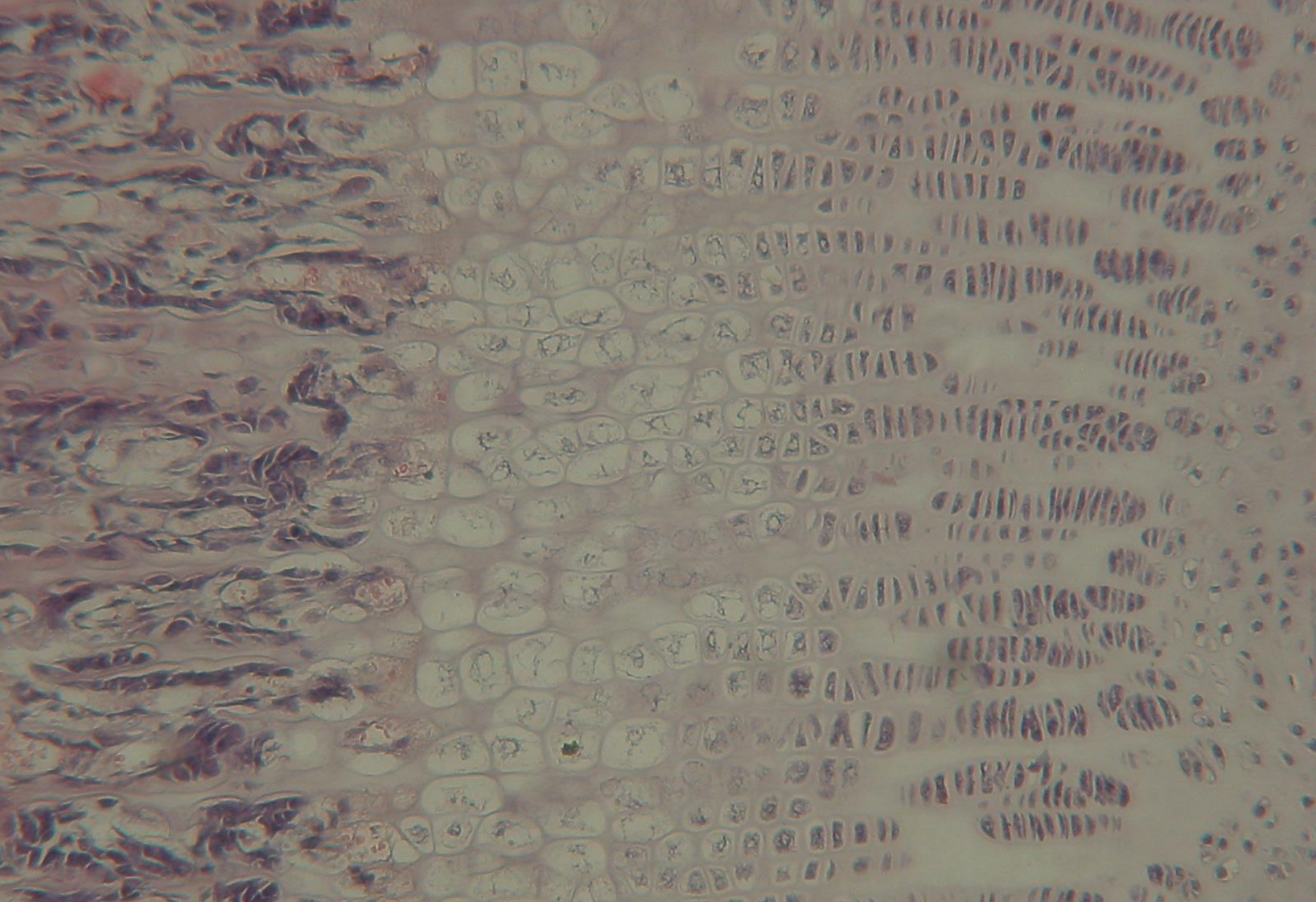

Chrząstka wzrostowa



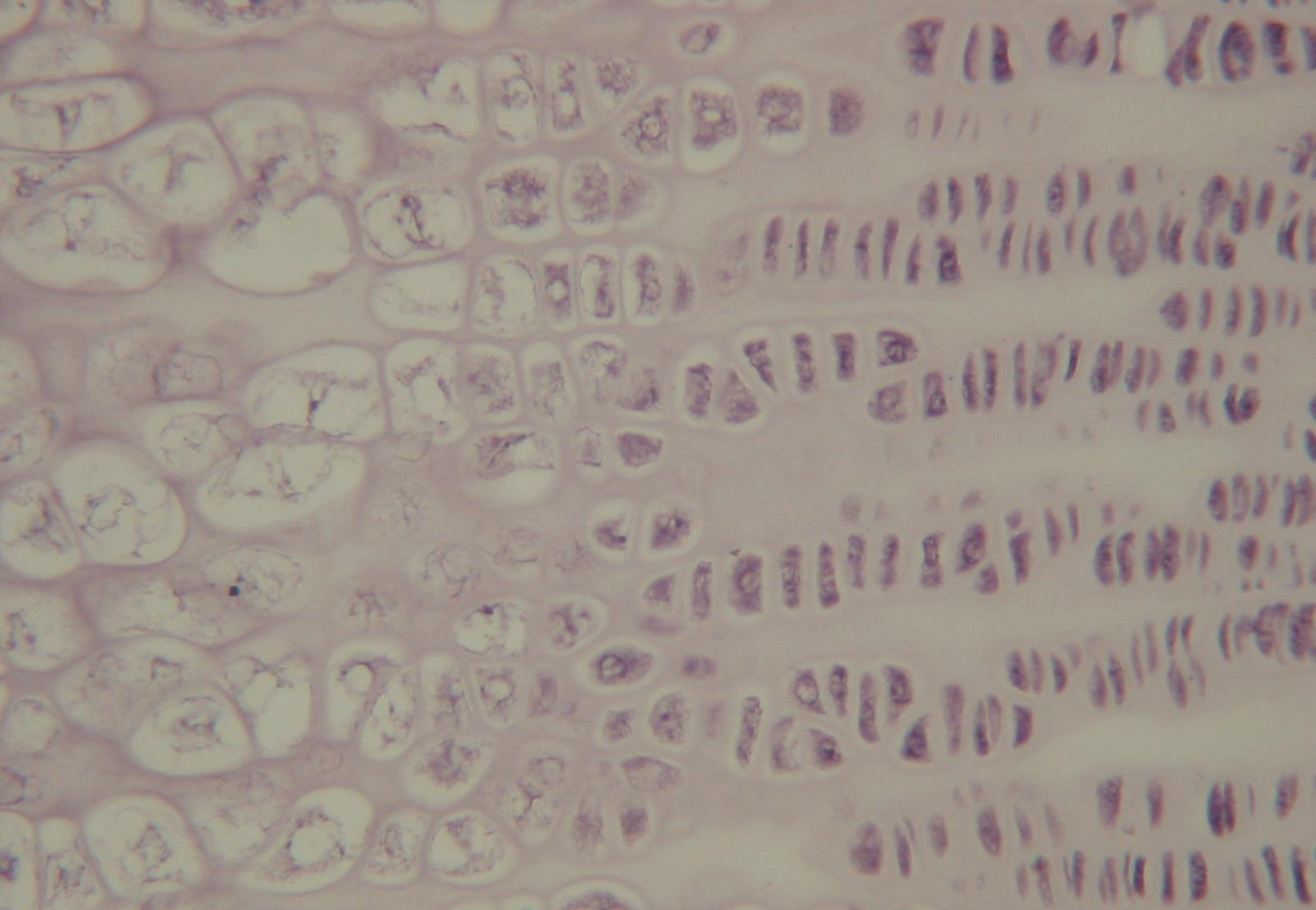

Chrząstka wzrostowa



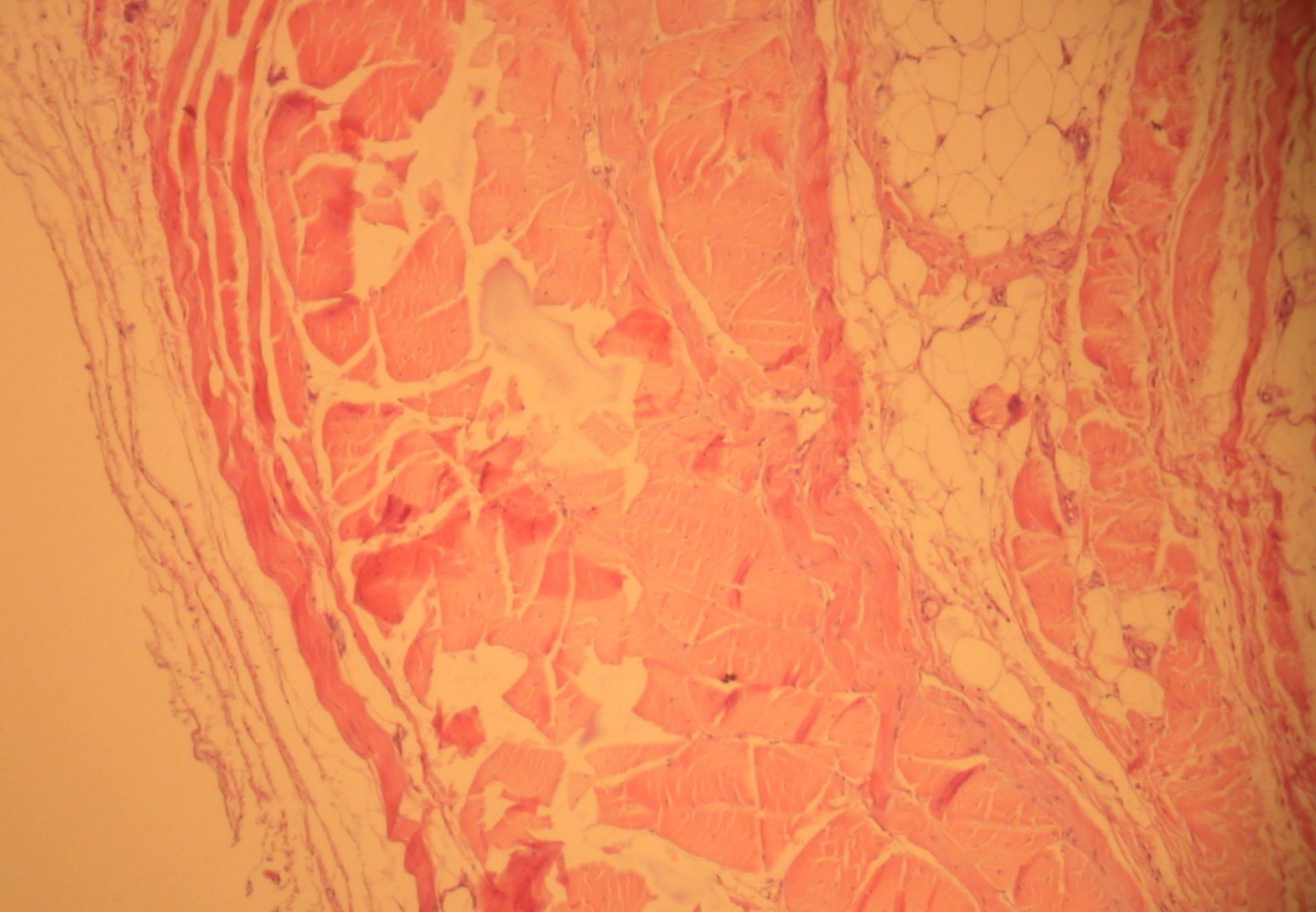

Torebka stawowa



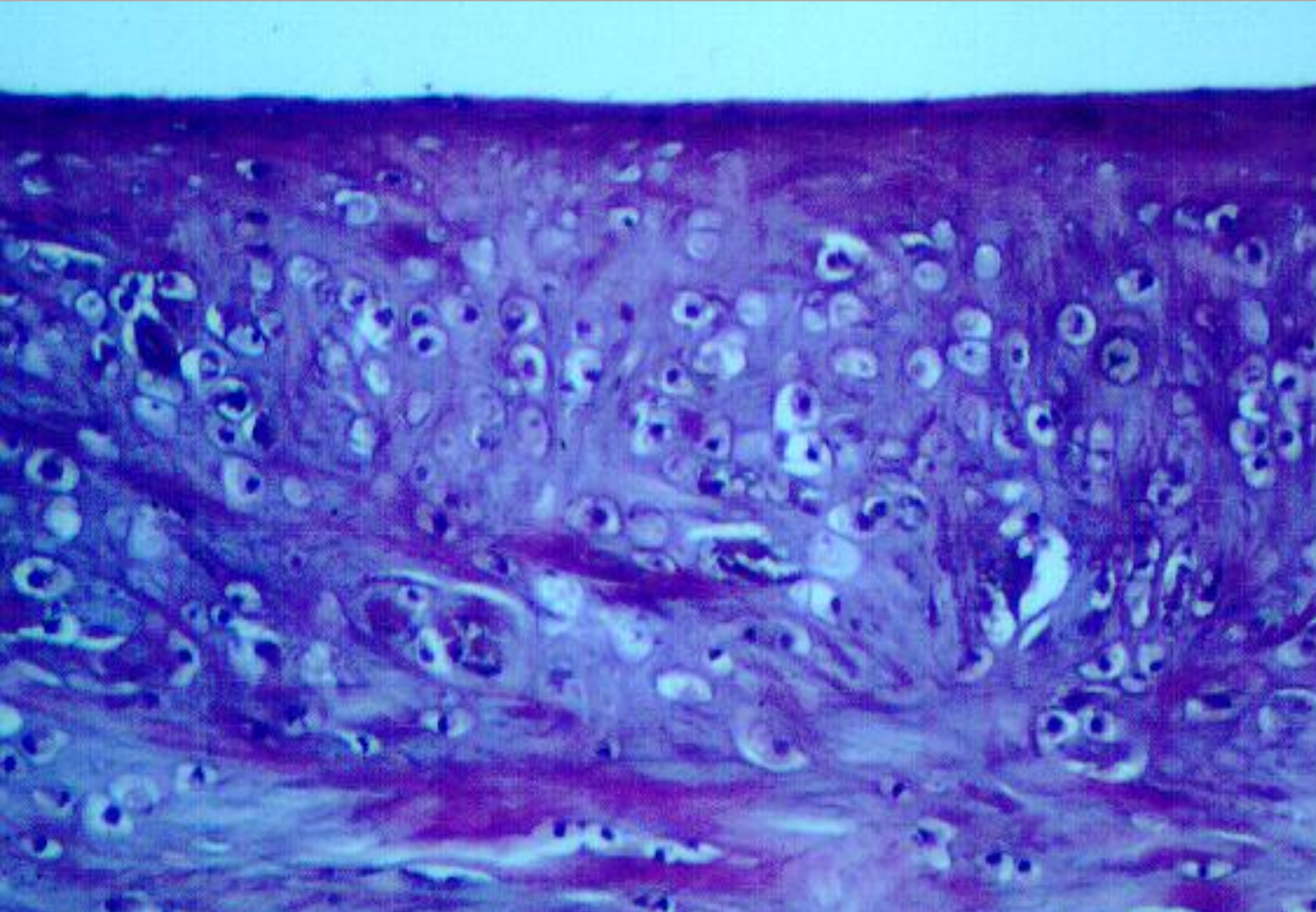

Torebka stawowa - królika



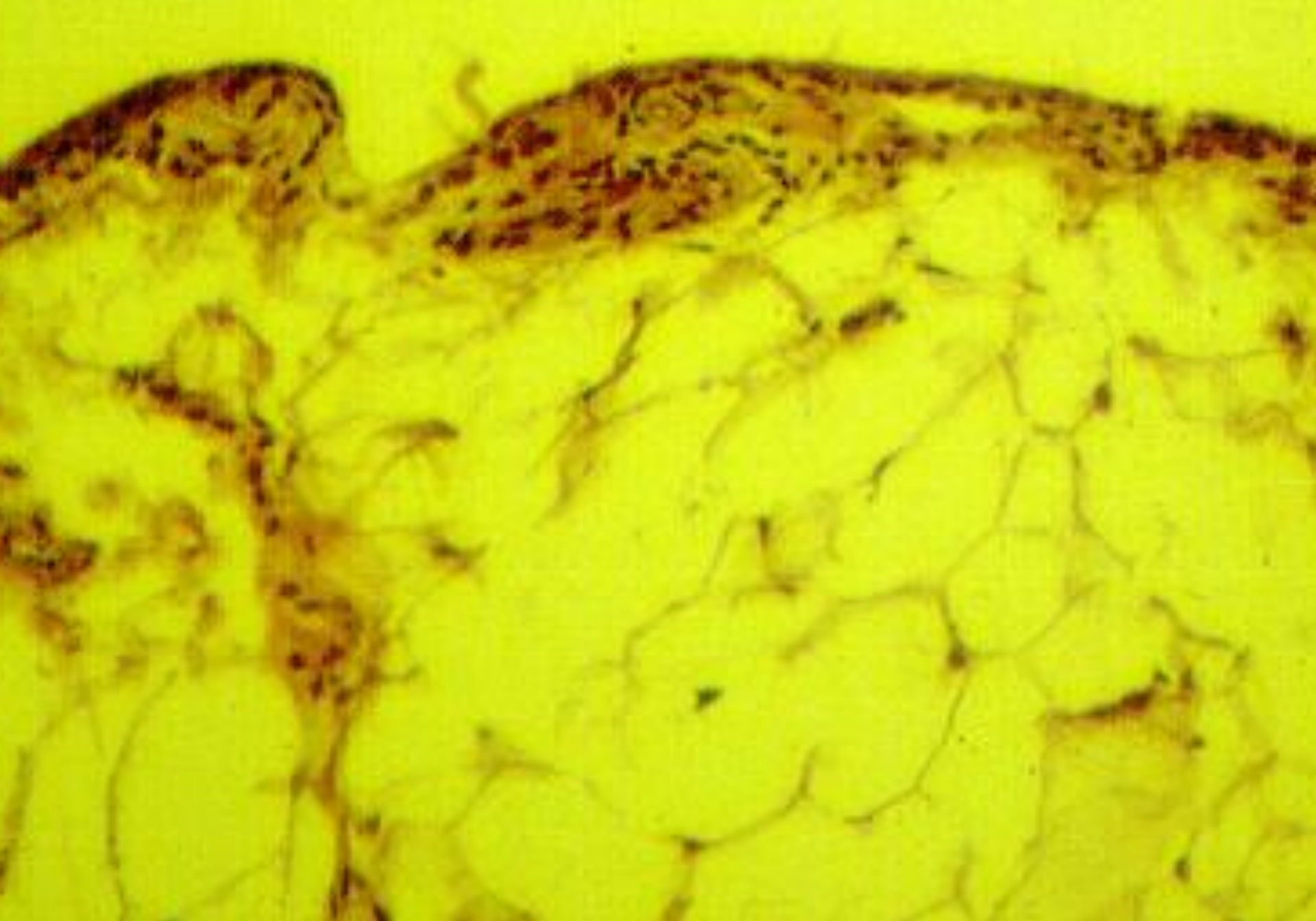

BŁONA MAZIOWA



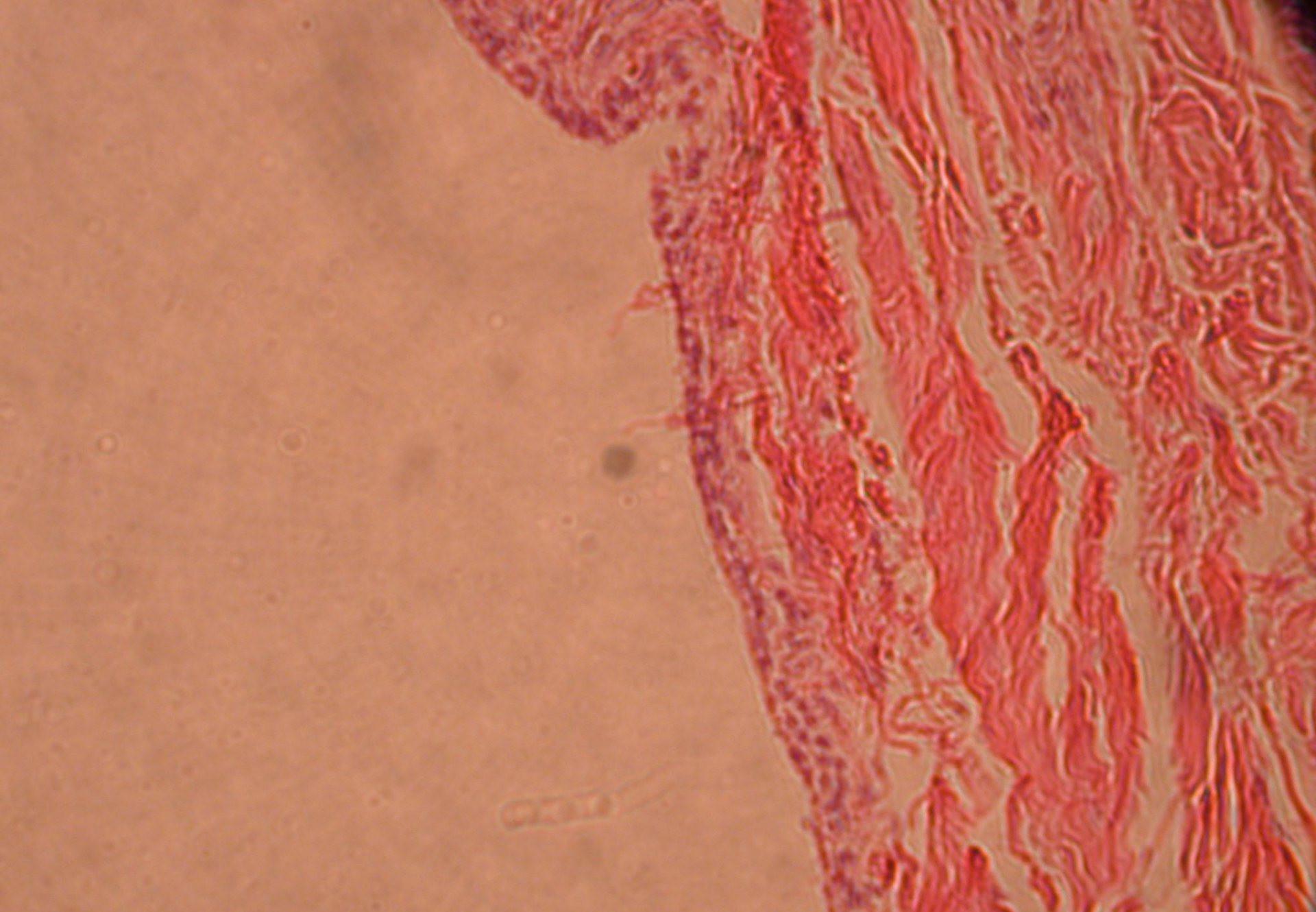

Błona maziowa



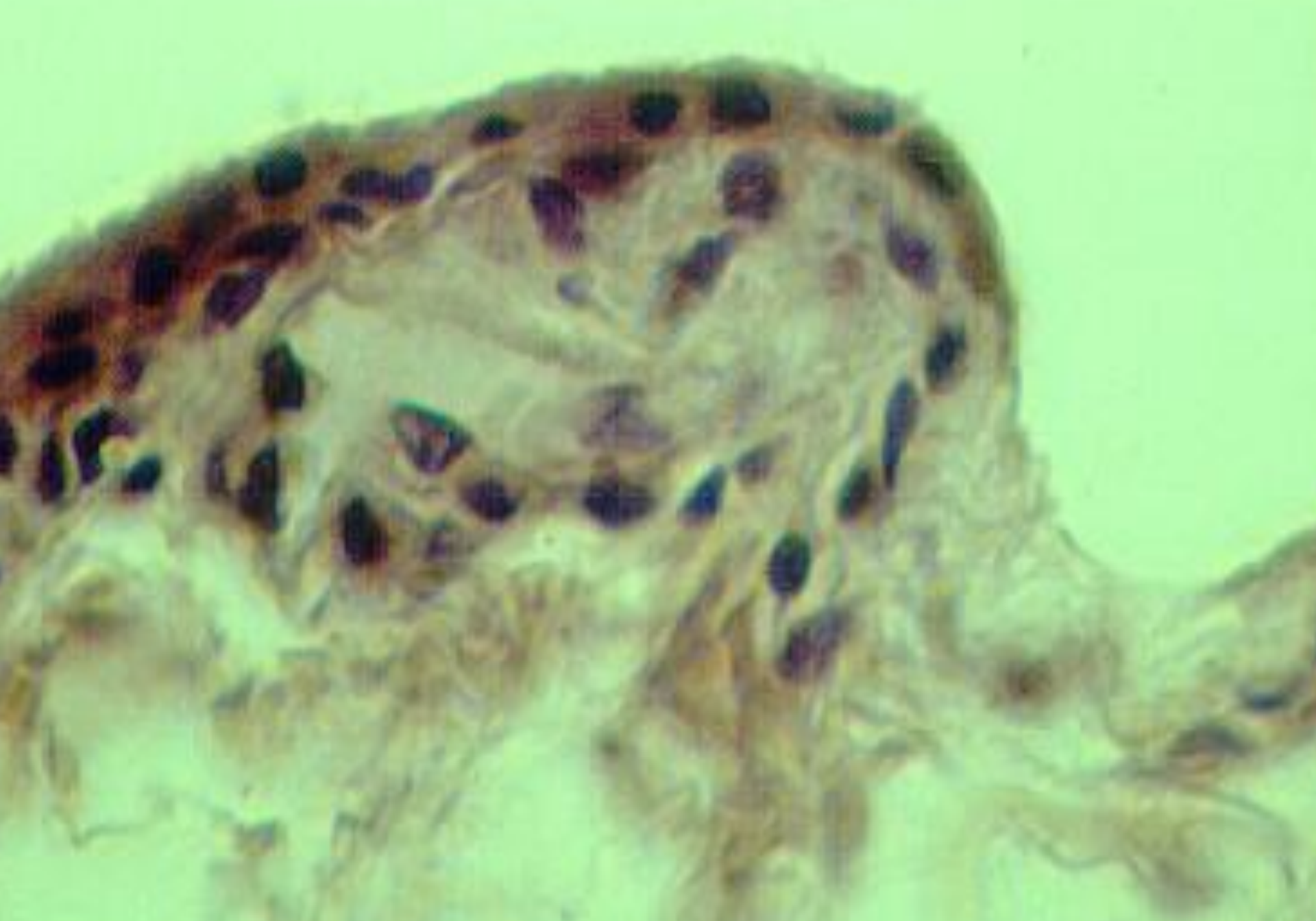

BŁONA MAZIOWA



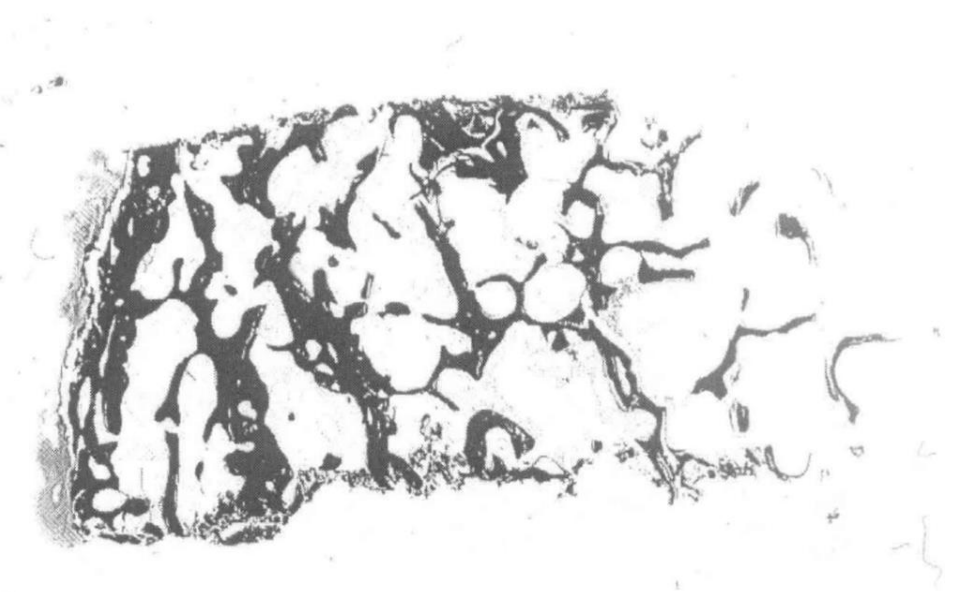

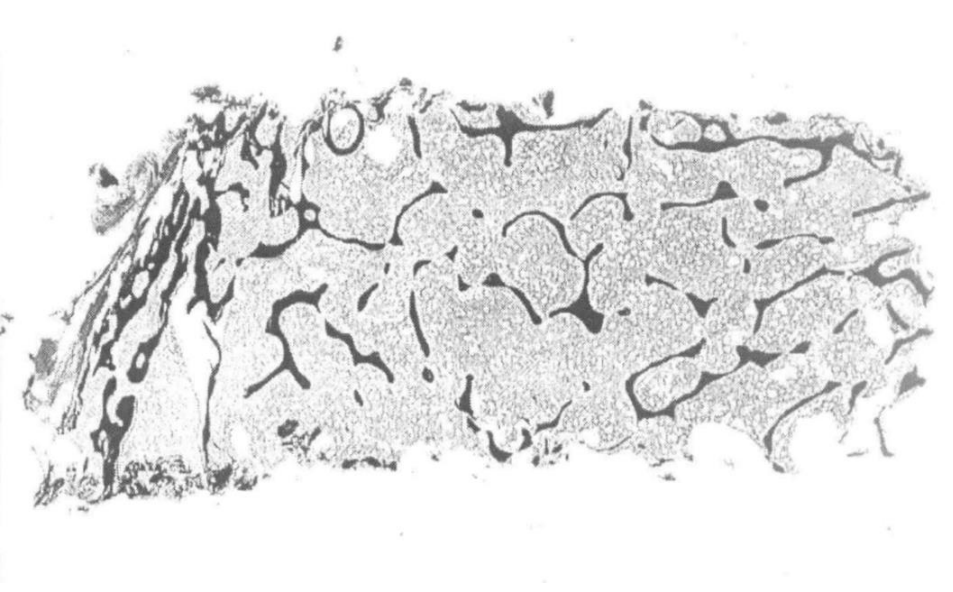

Beleczki kostne
kość prawidłowa, kość osteoporotyczna

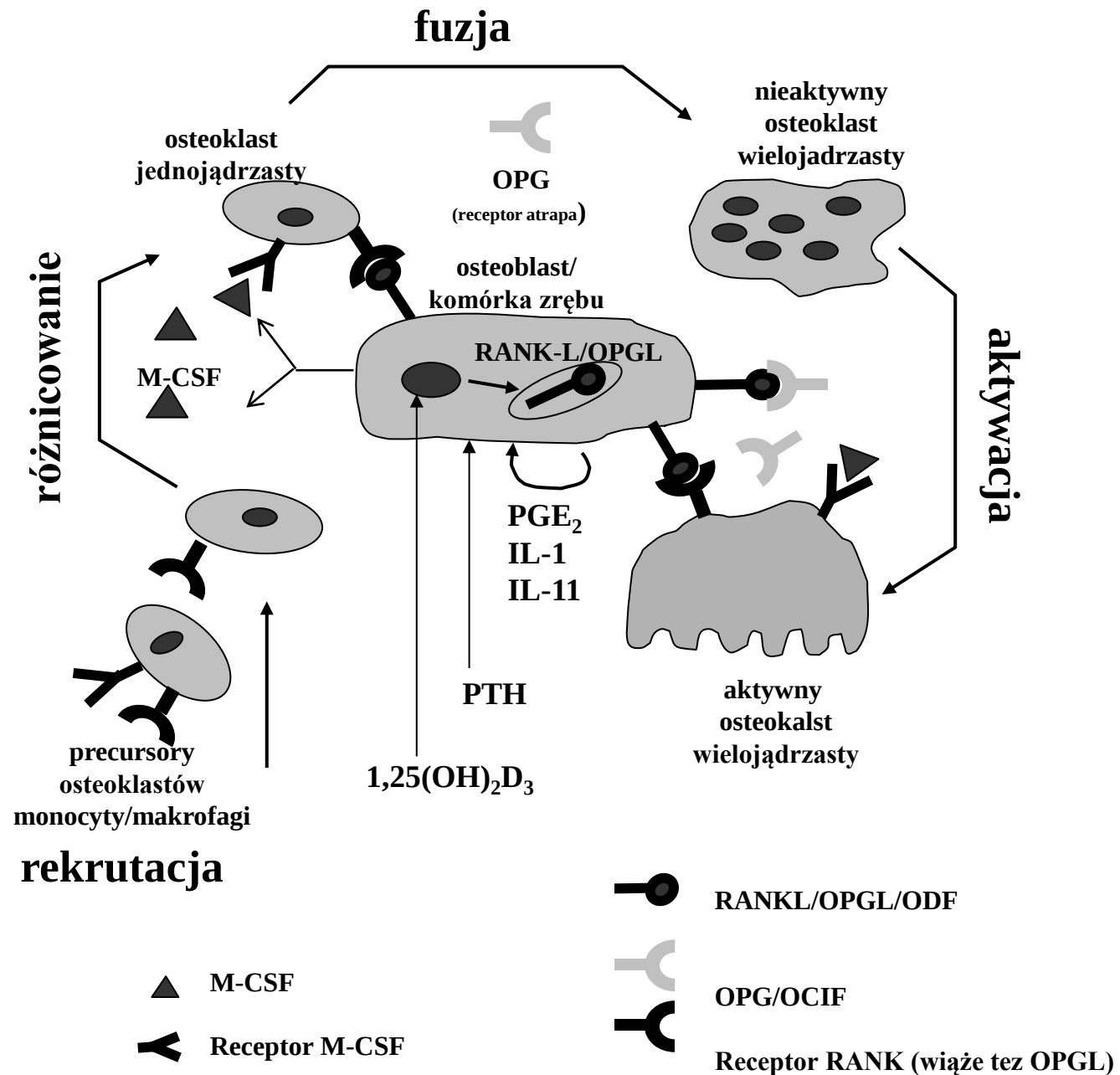

Regulacja metabolizmu kości

OSTEOPLAN+ p-DXA

UD Ultra Distal Female

MD Mid Distal Female



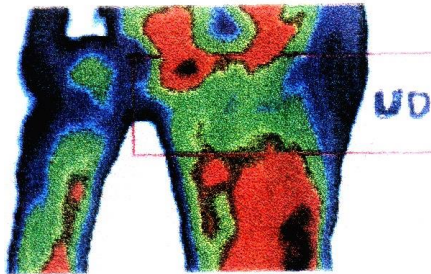

UD



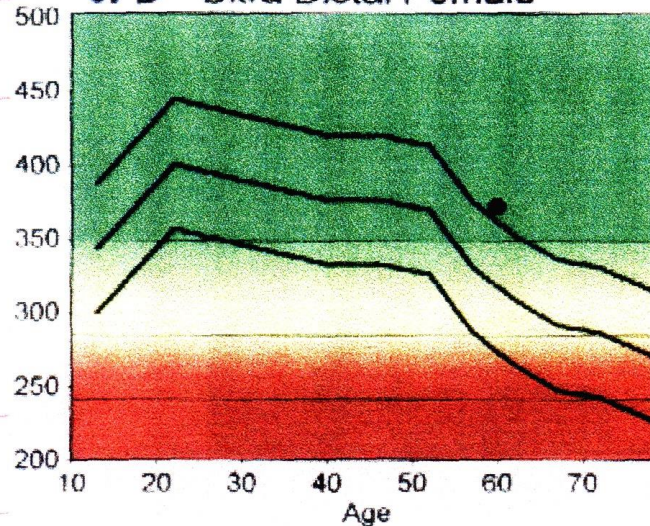

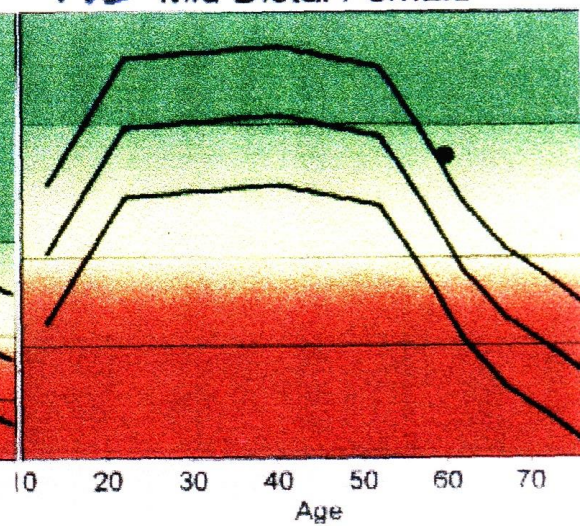

MD

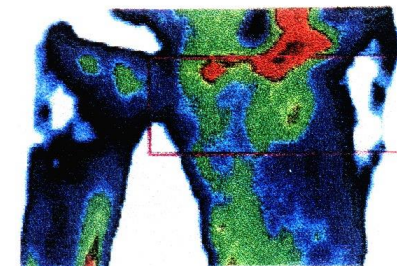

UD

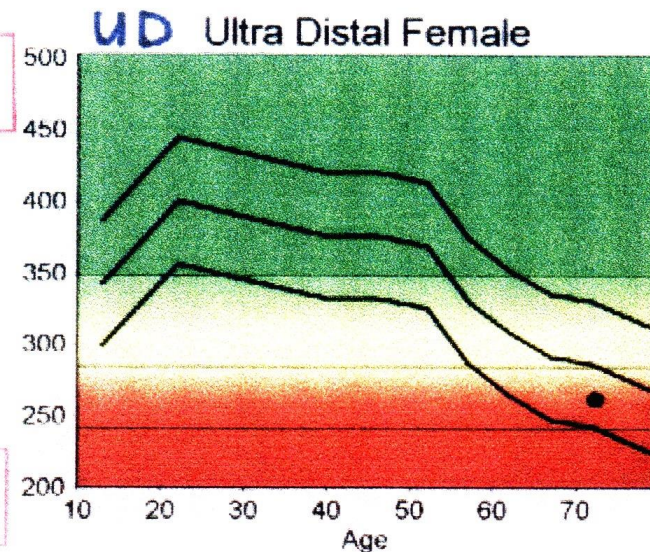

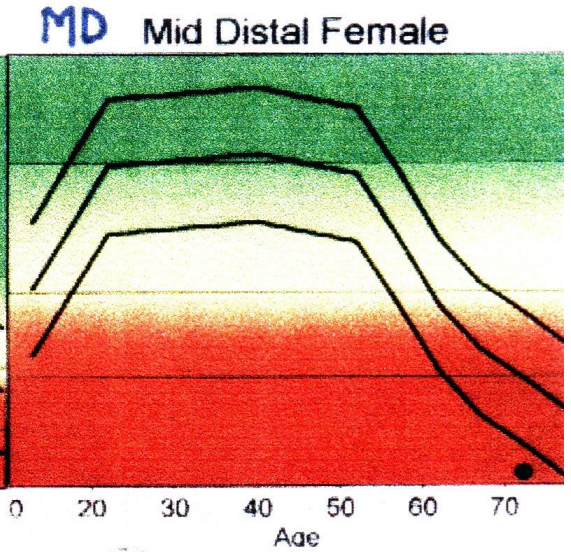

MD

Densytogram kości - przedramię

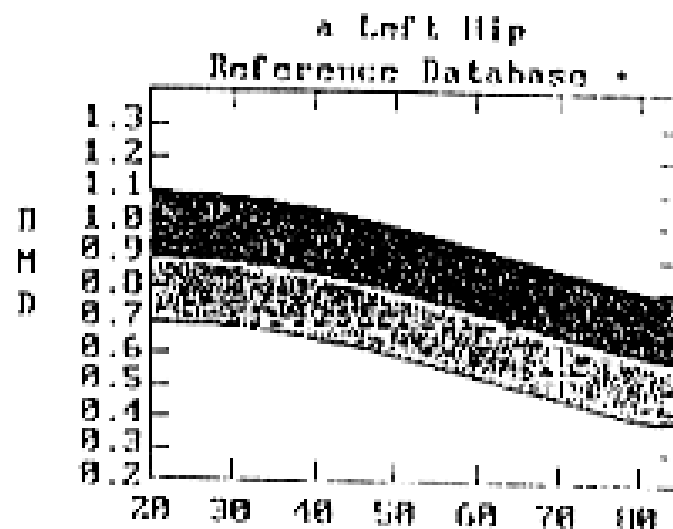

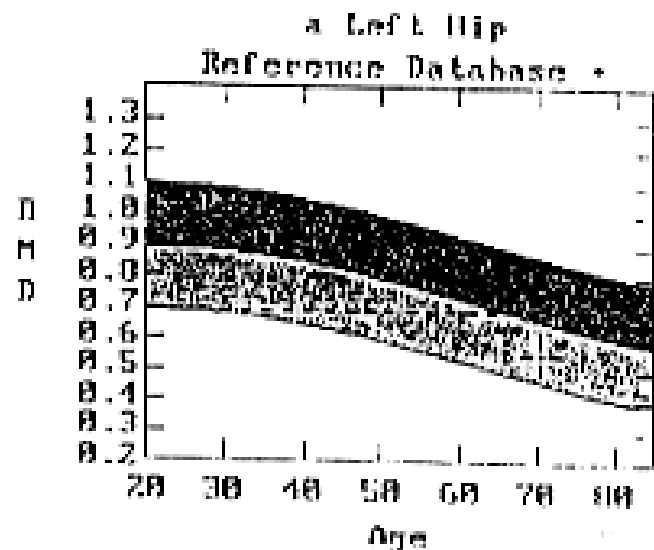

P88149680 Wed 14 Aug 1996 11:23
Name: ROM ZENI



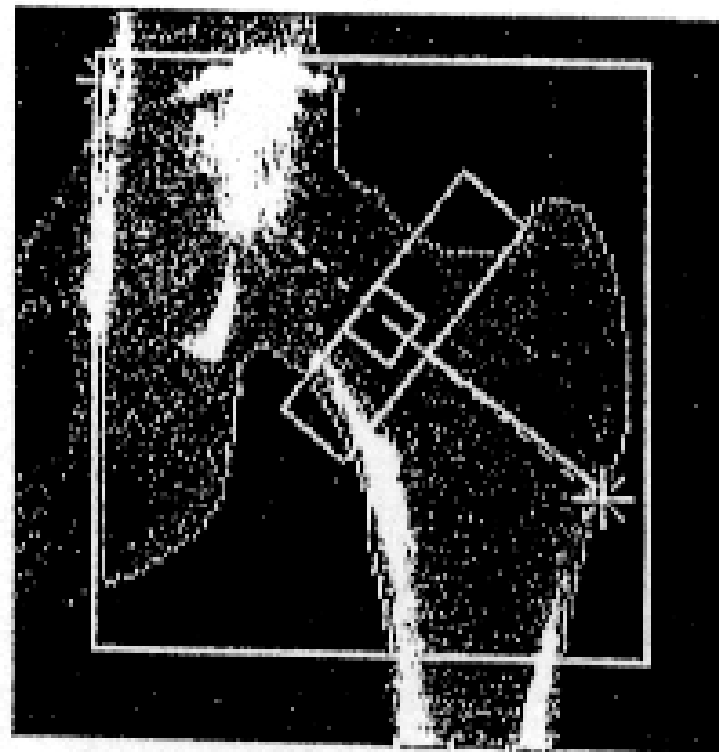

ZAKŁAD DIAGNOSTYKI OBRAZOWEJ
UKŁADU KOSTNO-STAWIOWEGO
PRACOWNIA DENSYMETRII KOŚCI
CENTRUM OSTEOPOROZY "OSTEOMED"
02-380 Warszawa, ul. Białczajska 4 (przy Dickensa)
Tel. 022 46 40 00

Densytogram kości - szyjka kości udowej



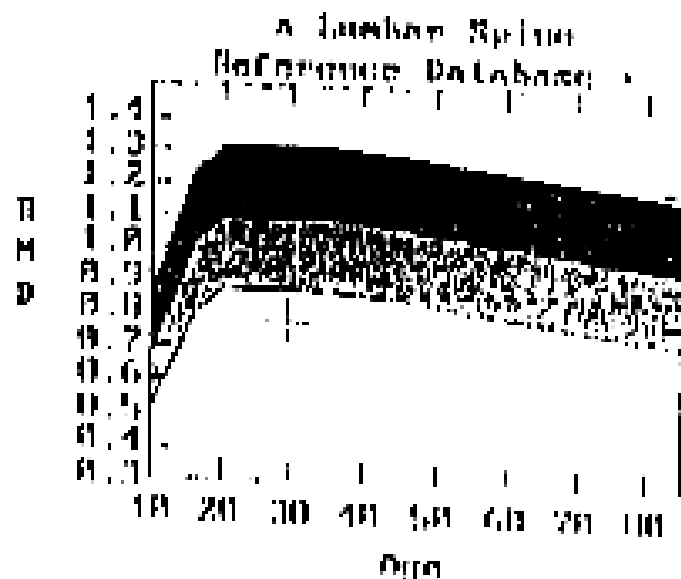

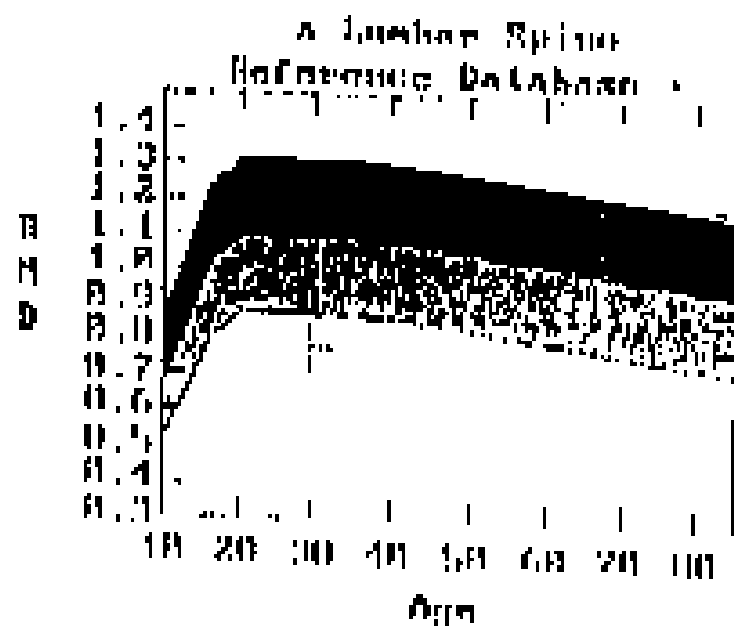

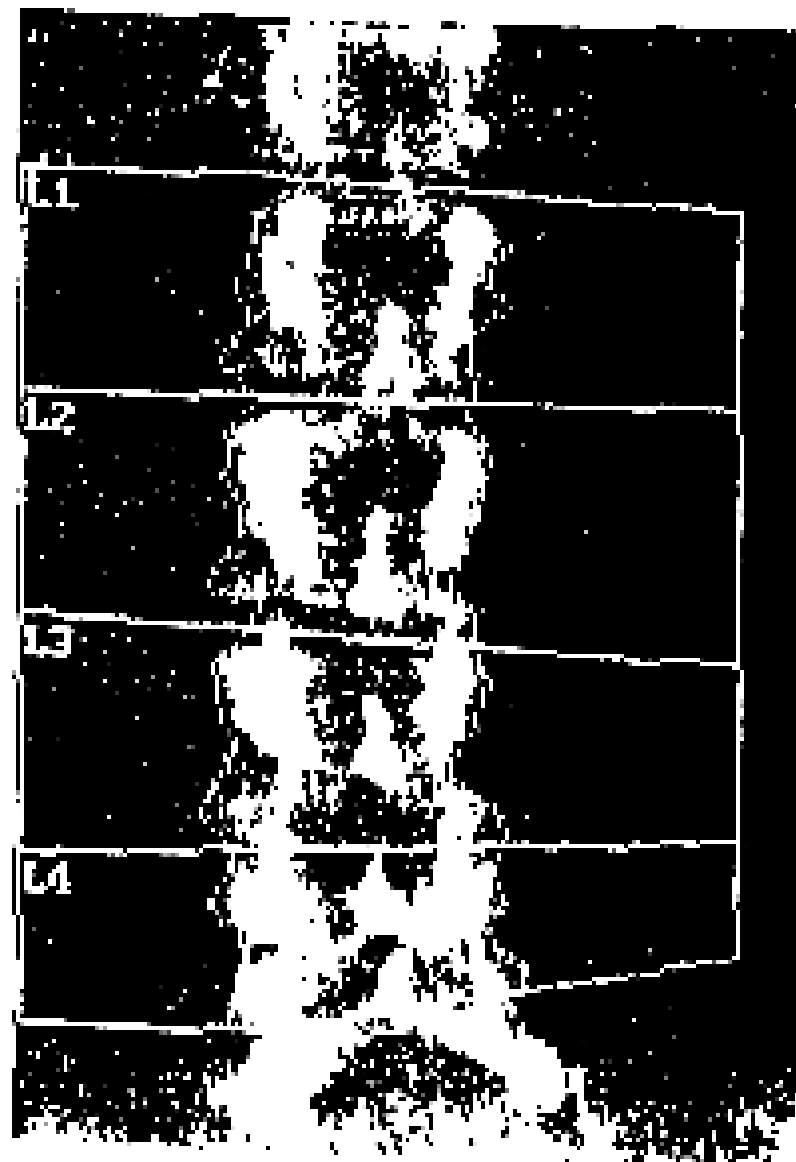

Densytogram kości - kręgosłup lędźwiowy